Ulna; diaphysis

ਰ, 21 yo

1st referral: 12.10.2011

HPI:

- In july, the patient noticed at the first time a small bump on the right forearm
- A radiograph showed no pathologies
- No increase in size since july
- No night-pain

PMH:

No previous surgery or disorders known



Ulna; diaphysis

clinical findings:

- Normal integument
- Tender to palpation over the proximal dorsal ulna
- Immobile
- Surrounding muscles move freely
- Neurovascular intact



Ulna; diaphysis Xray: June 26th, 2011

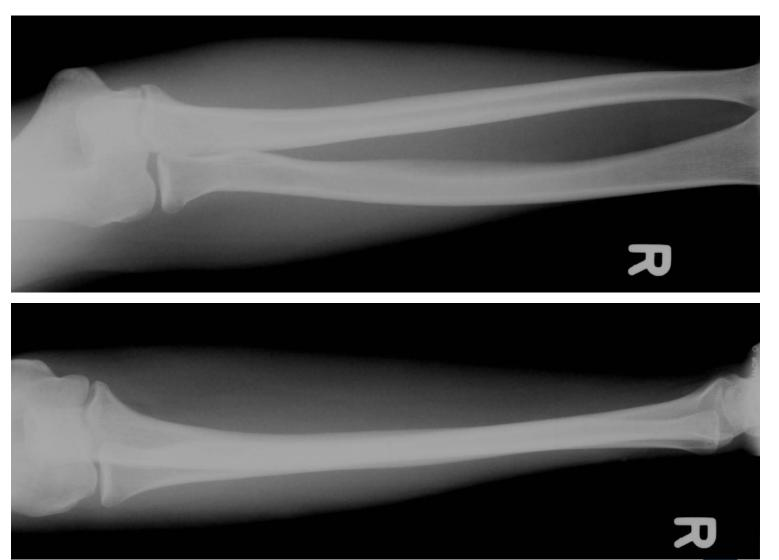

Sarc maSurgery

Ulna; diaphysis MRI: September 12th, 2011

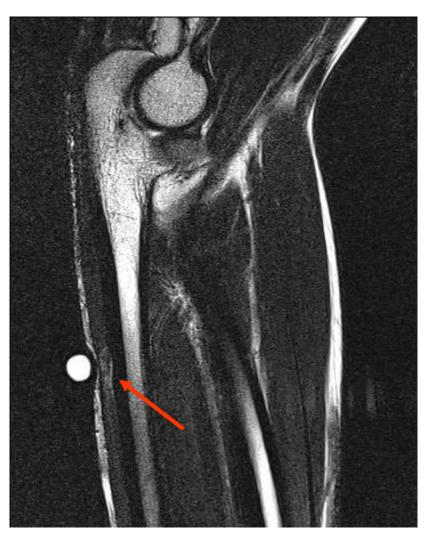

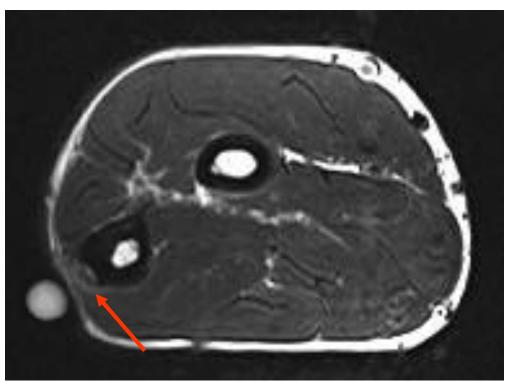



Ulna; diaphysis MRI: September 12th, 2011

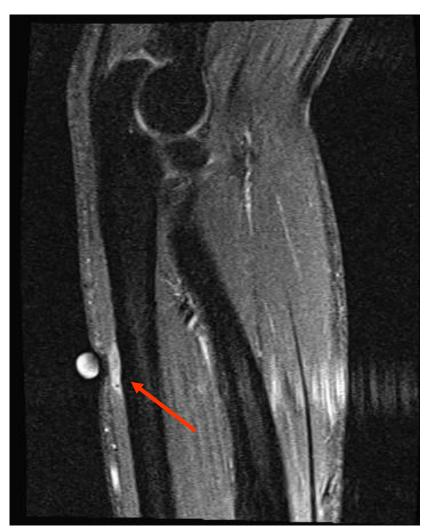

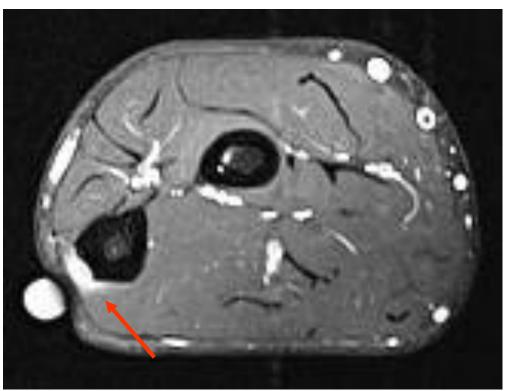



Ulna; diaphysis MRI: October 22nd, 2011

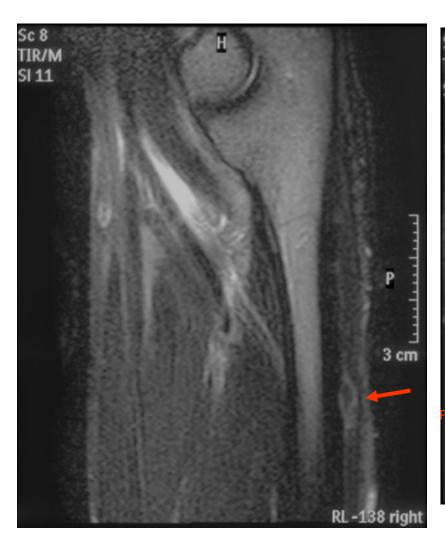

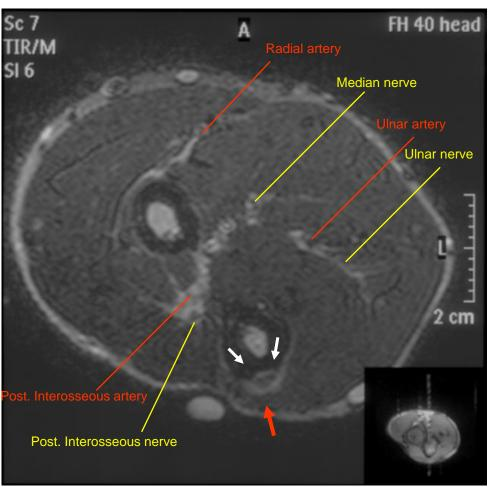



Ulna; diaphysis MRI: October 22nd, 2011

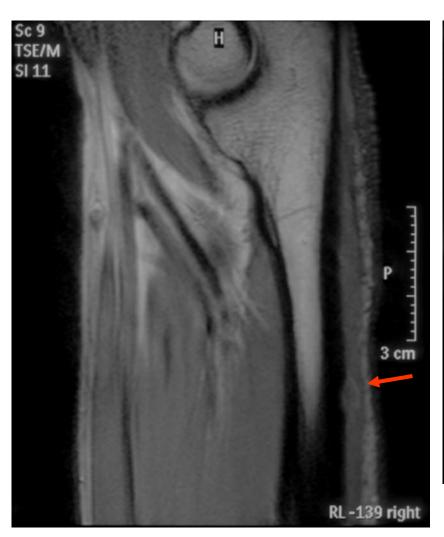

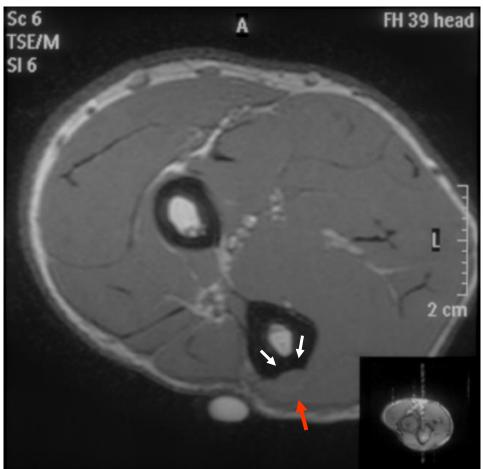



Ulna; diaphysis Resection biopsy: December 13th, 2011

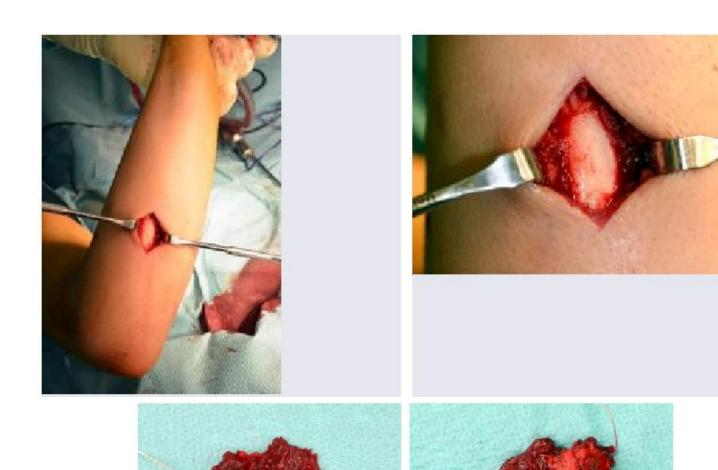



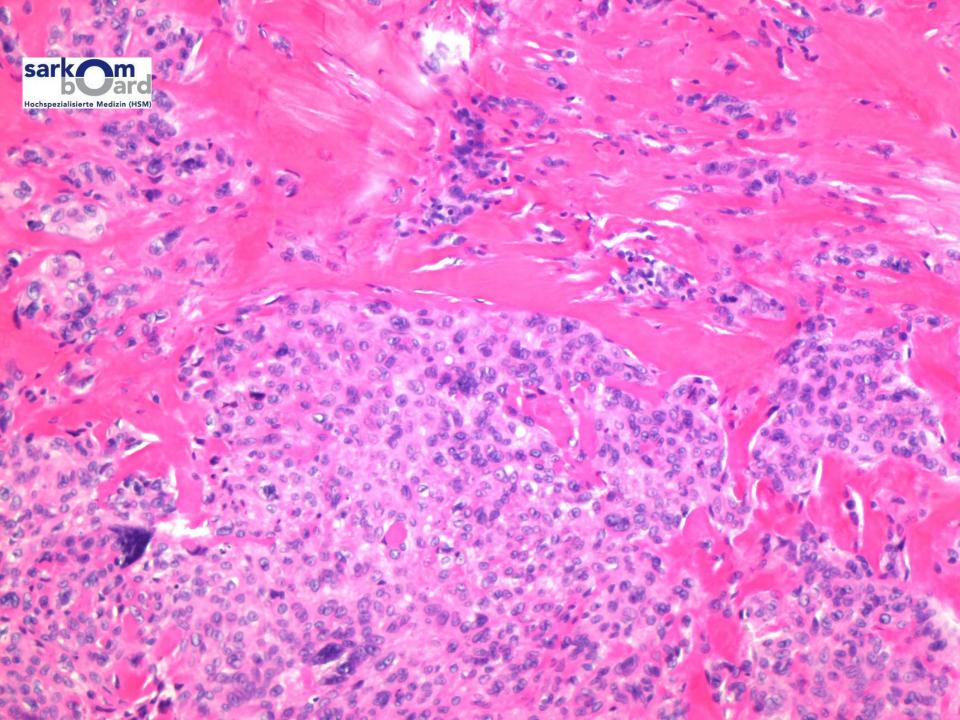

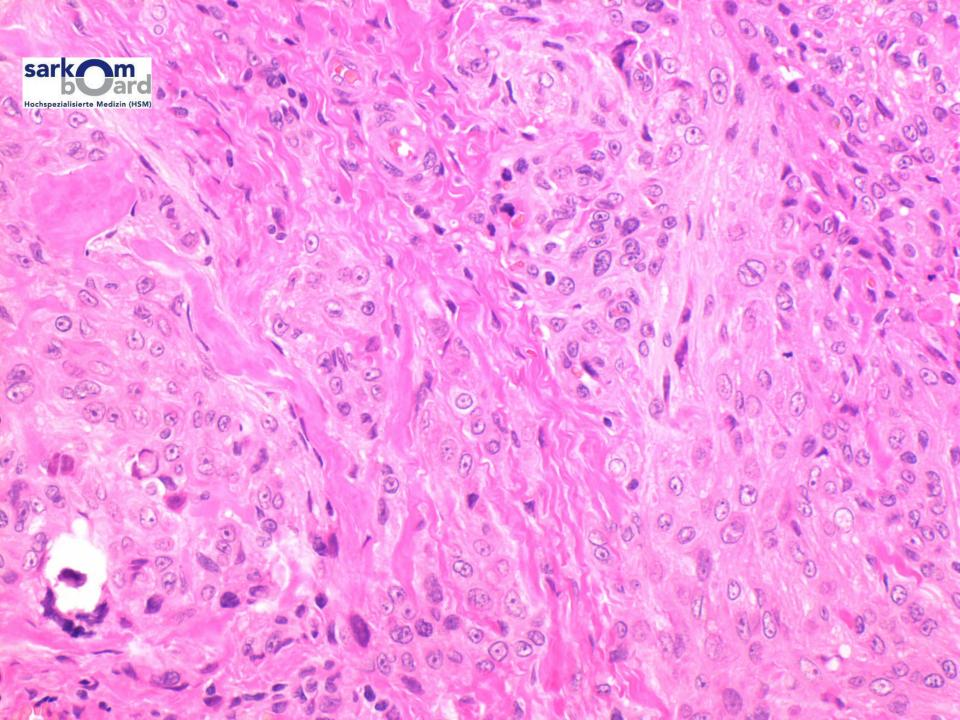

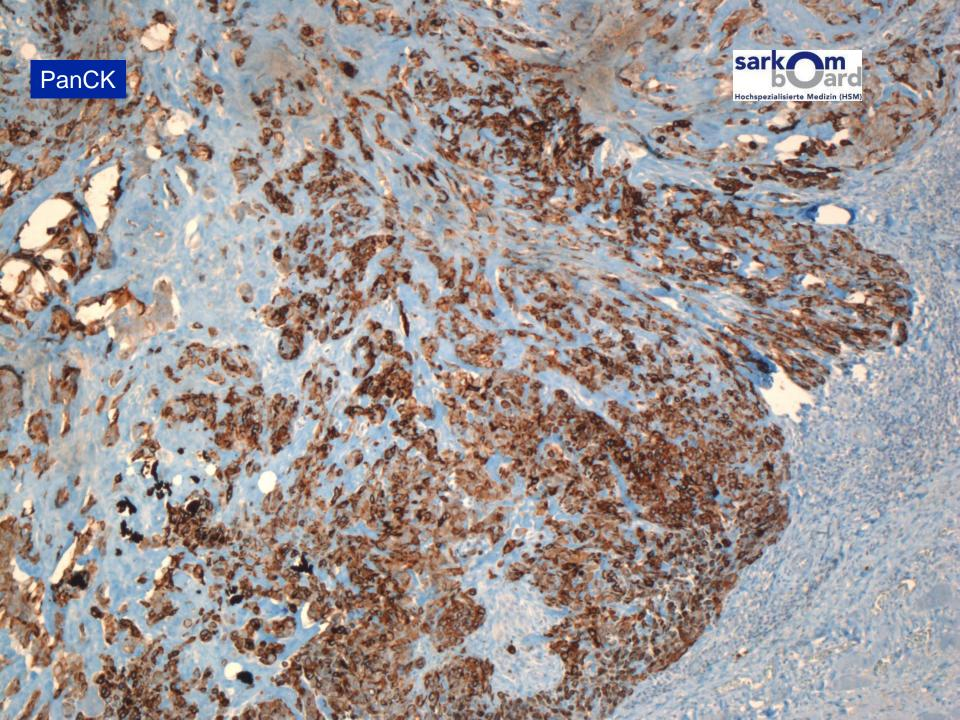

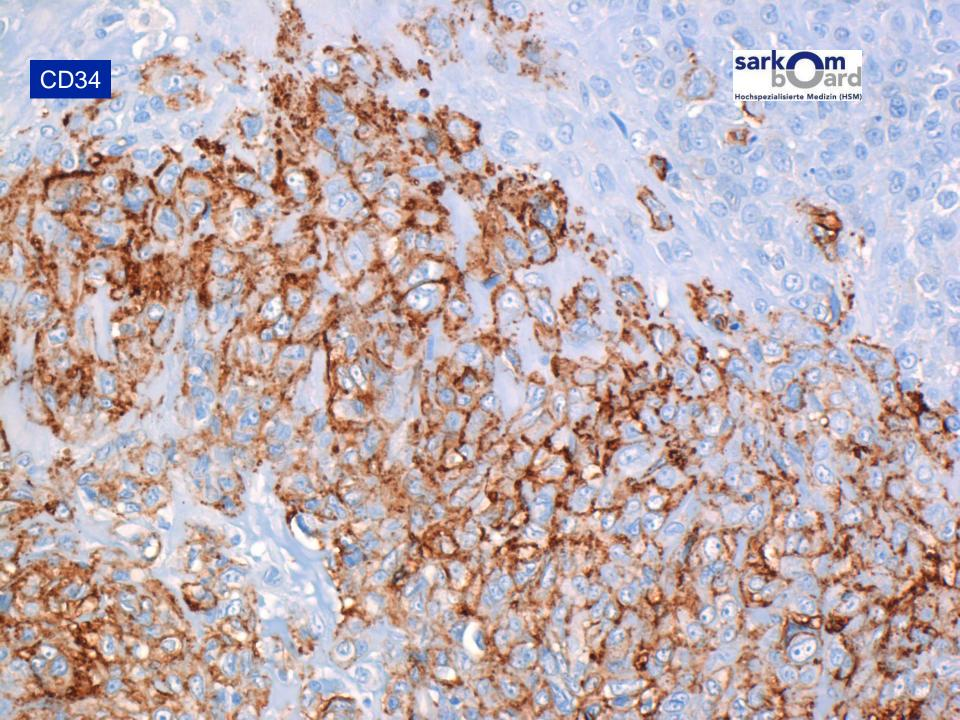

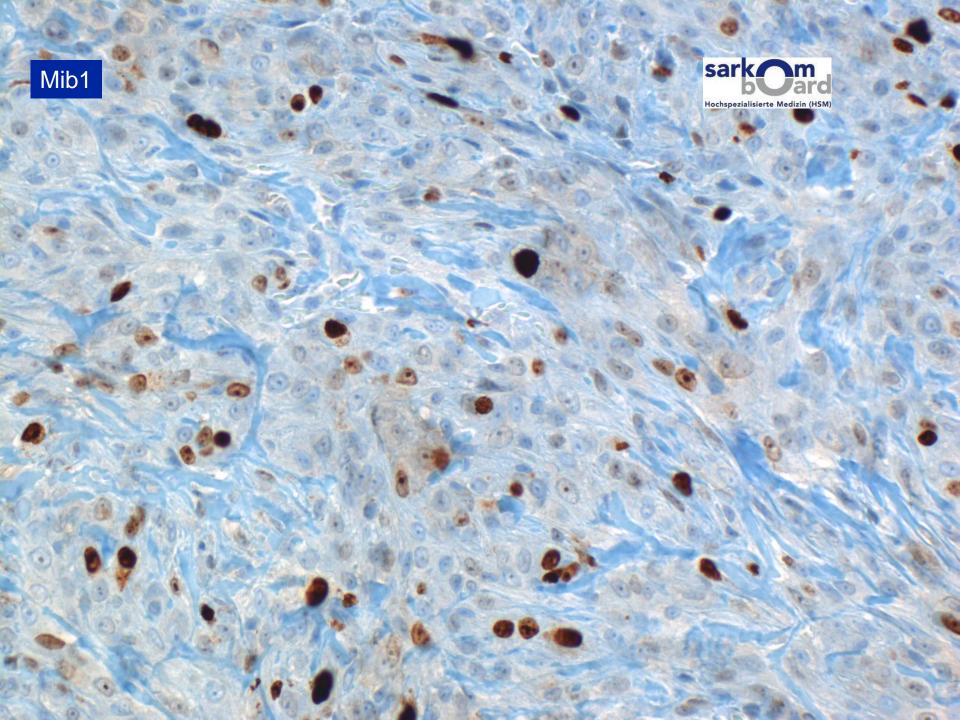

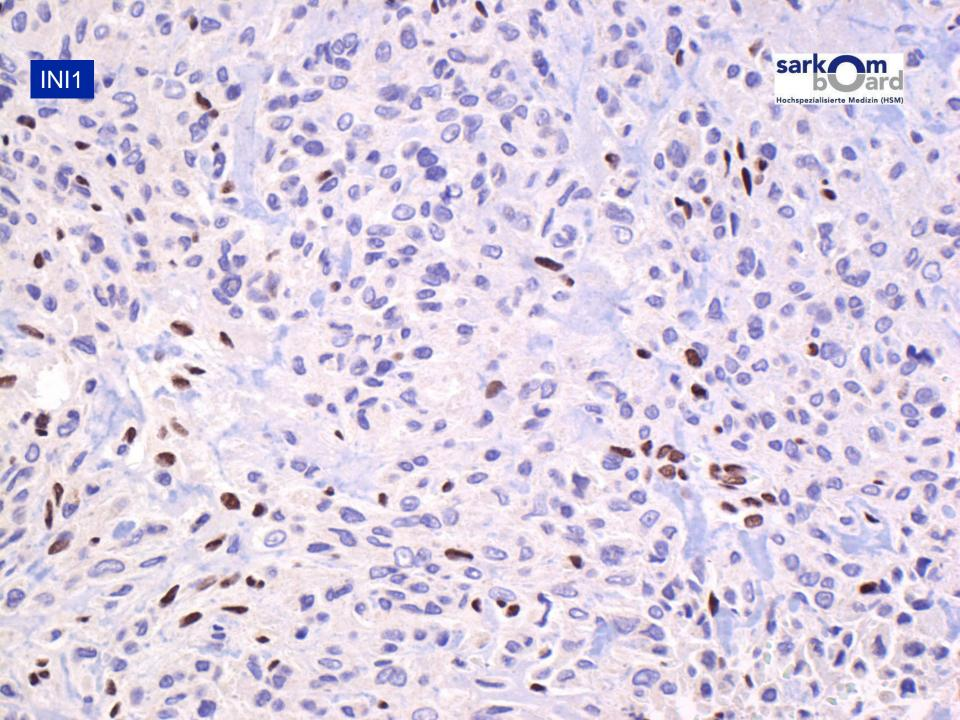

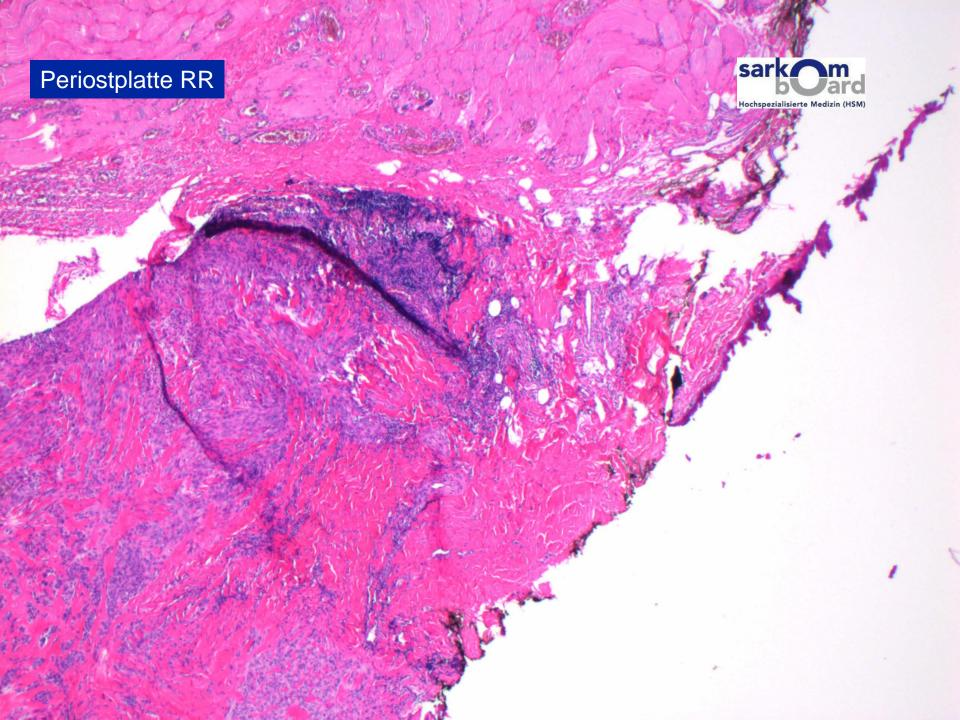

Ulna; diaphysis Result Biopsy: December 13th, 2011

Diagnose

Exzisionsbiopsiematerial (Ulnadiaphyse rechts) mit einem max. 13 mm grossen Infiltrat eines epithelioiden Sarkoms vom klassischen Typ (vgl. Kommentar).

- -

Kommentar

Das Tumorgewebe befindet sich grossflächig im als Periostplatte bezeichneten Resektionsrand, so dass man von einer Knocheninfiltration ausgehen muss.

Epithelioide Sarkome breiten sich häufig diskontinuierlich entlang der Faszien und Sehnen entlang, von distal gelegenen Tumoren Richtung proximal - bestehen klinische / bildgebende Hinweise auf eine weitere Tumormanifestation in der ipsilateralen ditalen Extremität (vor allem Hand), welche einen allfälligen Primärtumor darstellen könnte?



Ulna; diaphysis MRI: January 6th, 2012

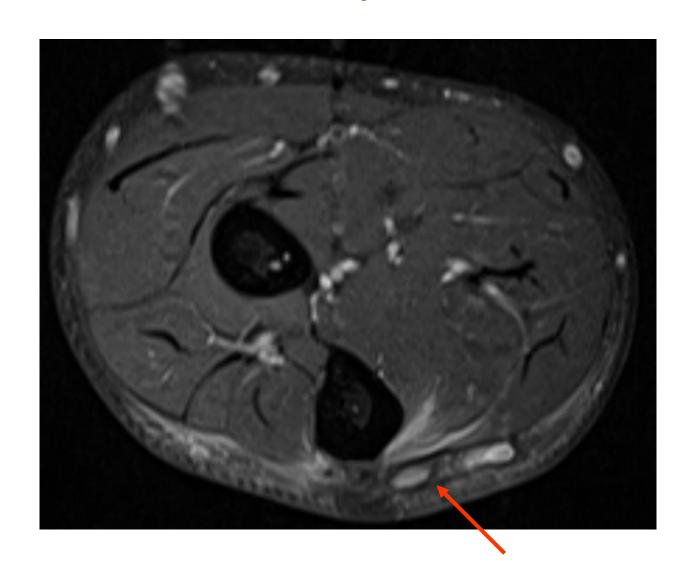



Ulna; diaphysis MRI: January 6th, 2012

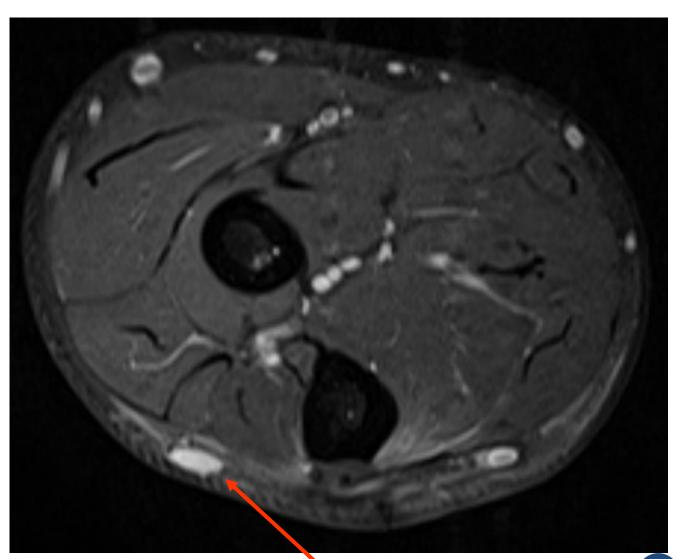

Sarc maSurgery

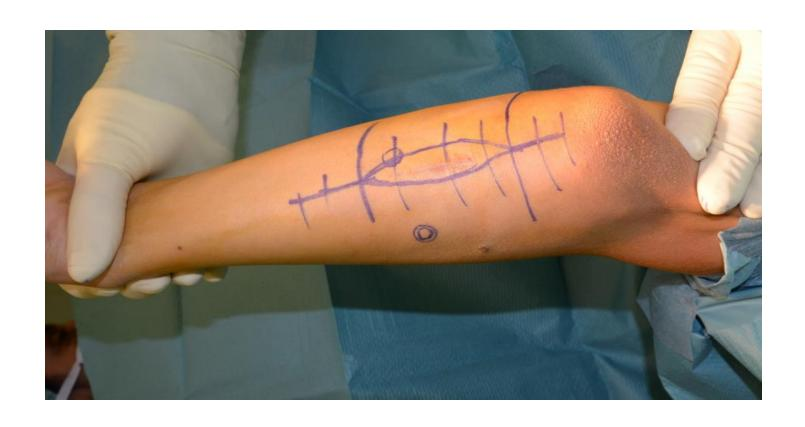



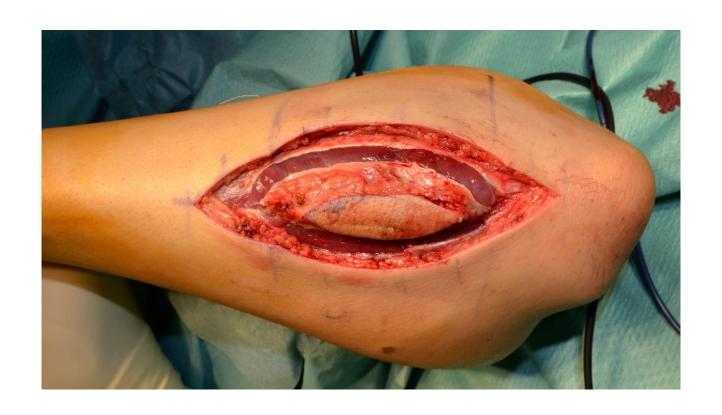



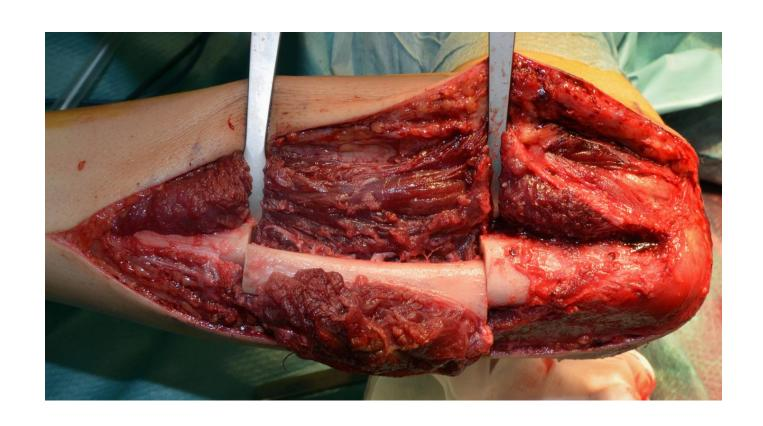



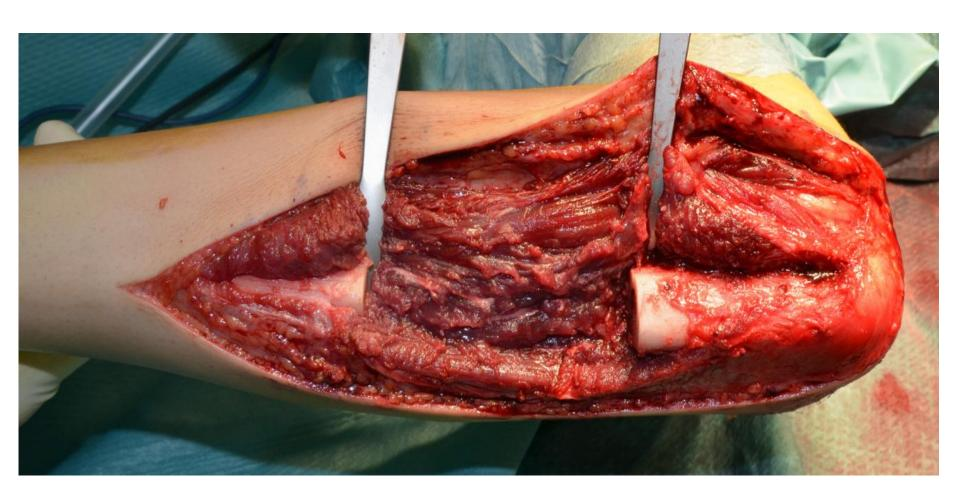



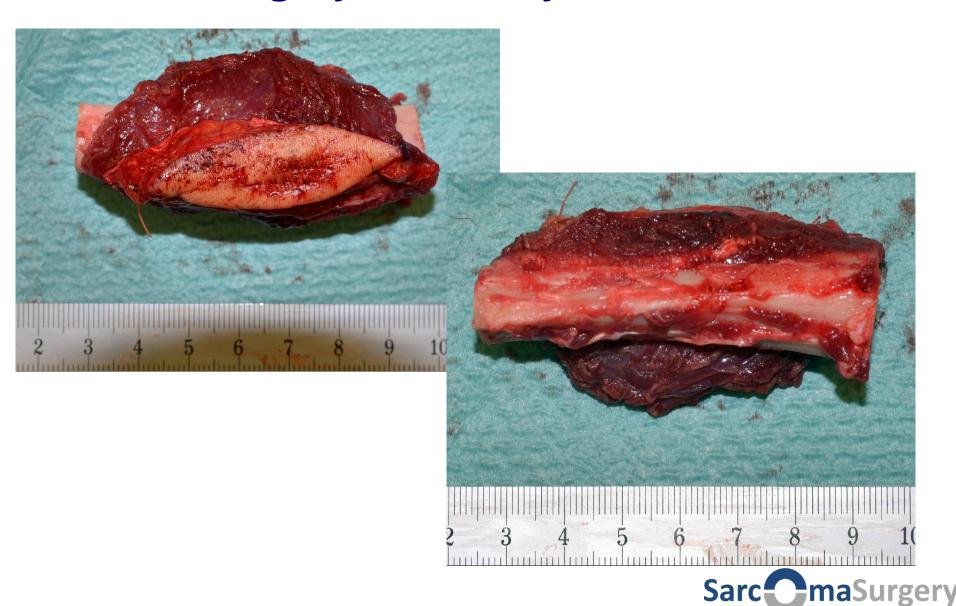

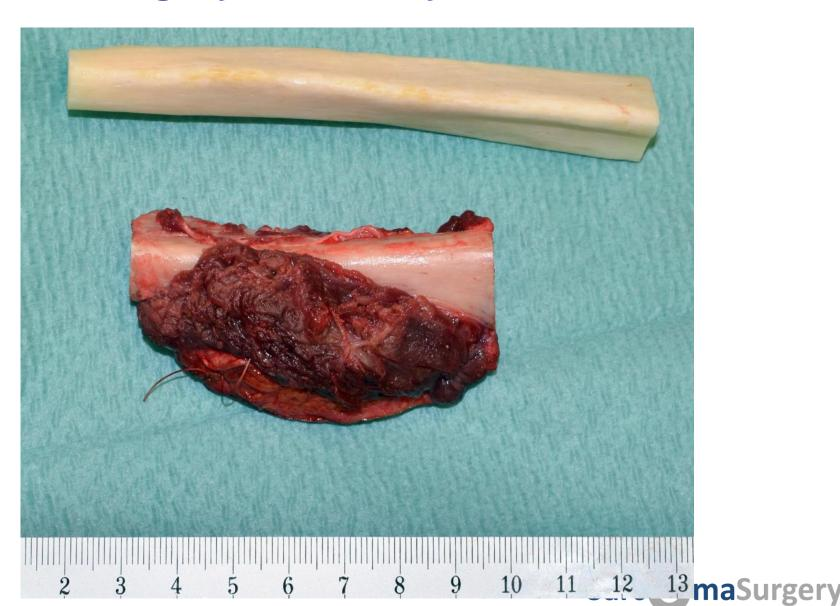

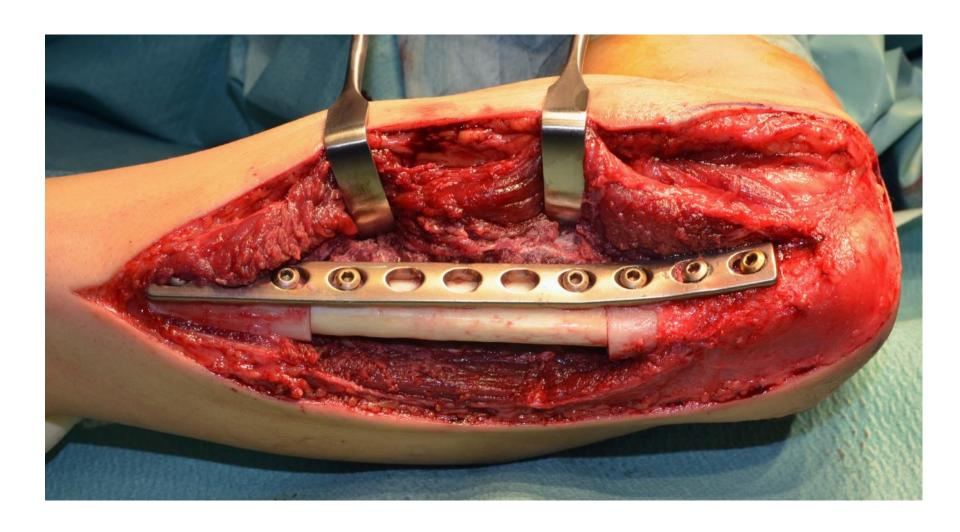



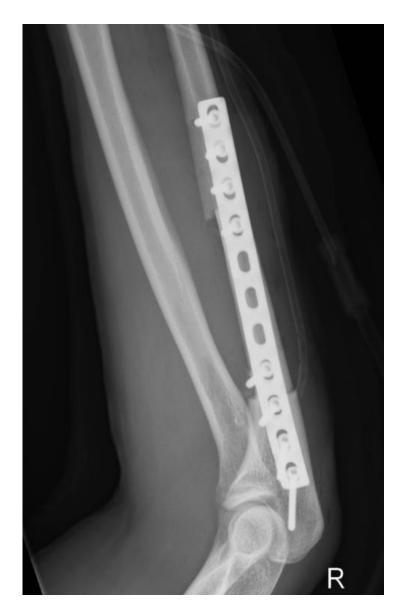

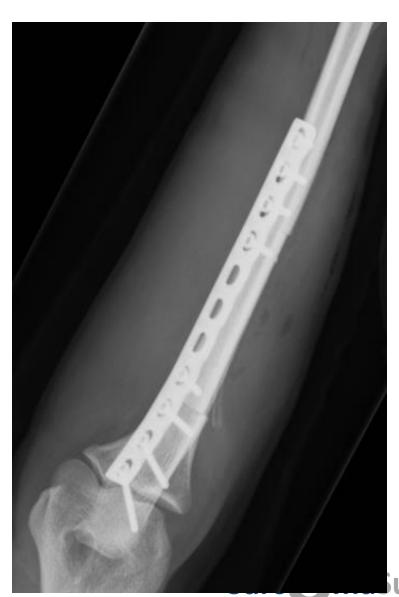

Ulna; diaphysis Sonography: February 22nd, 2012

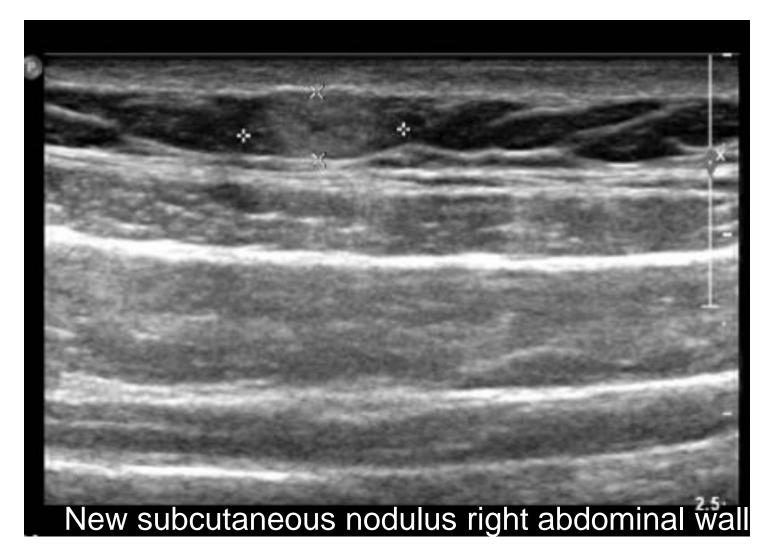



Ulna; diaphysis MRI: February 22nd, 2012

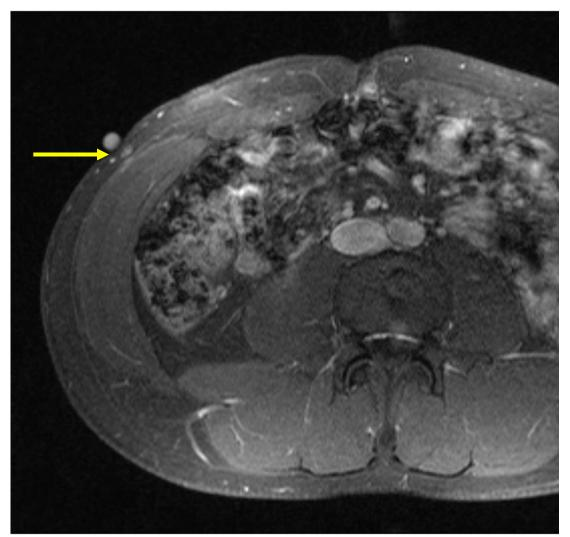

Ulna; diaphysis MRI: February 22nd, 2012

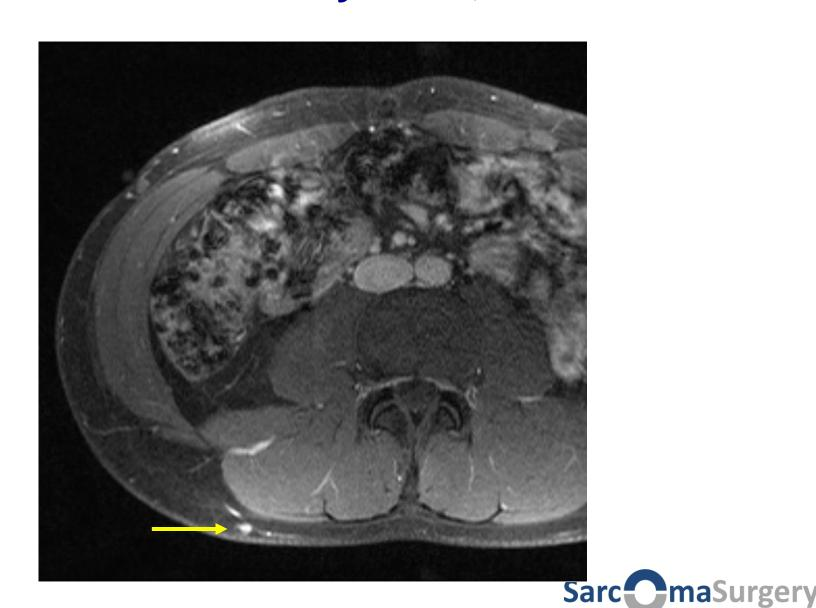

Ulna; diaphysis Sonography: April 2nd, 2012

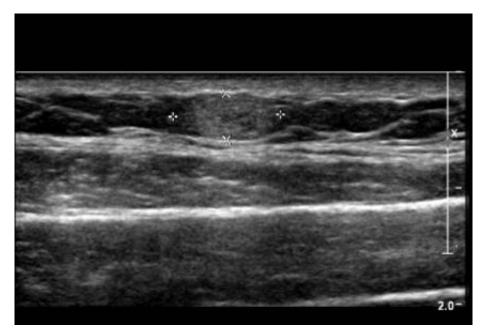

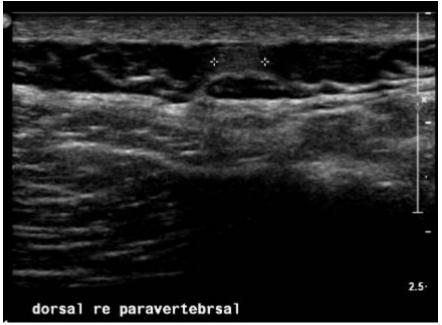



Ulna; diaphysis Xray: April 2nd, 2012

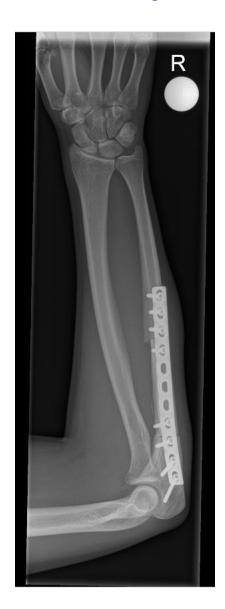

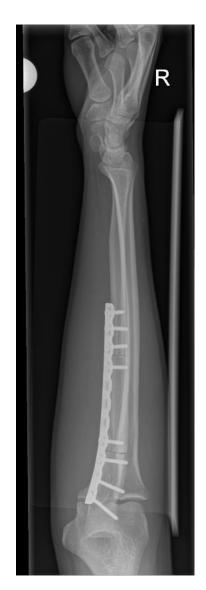



Ulna; diaphysis Surgery: April 3rd, 2012

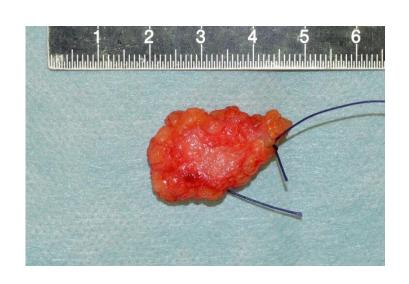

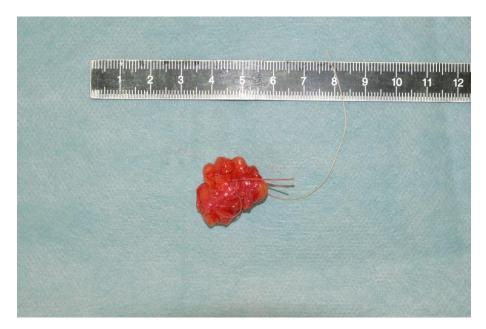



Ulna; diaphysis Surgery: April 3rd, 2012

Diagnose

B 2012.17576+77: Zwei Weichteilexzisate mit Angiolipomen (2 und 1,7cm im Durchmesser).Keine Malignität (Abdomen, paravertrebral rechts).



Ulna; diaphysis Sarcoma- Board: Aplril 12th, 2012

Diagnosis:

Angiolipom, no malignity

-Plaining follow-up after discharge the hospital



Ulna; diaphysis Follow-up RX: June 03, 2013

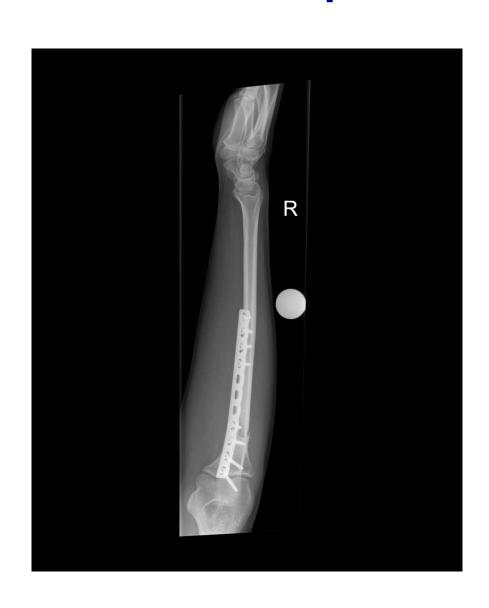

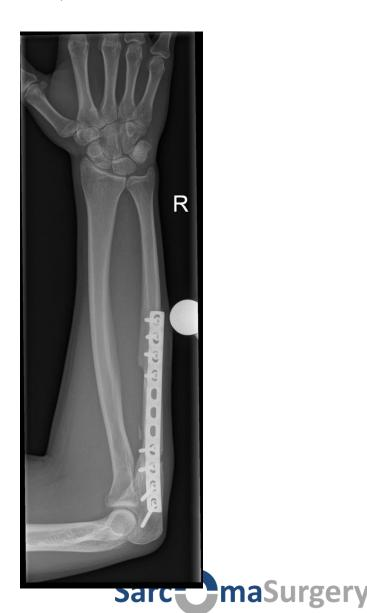

Ulna; diaphysis Follow-up CT- Thorax: June 03, 2013

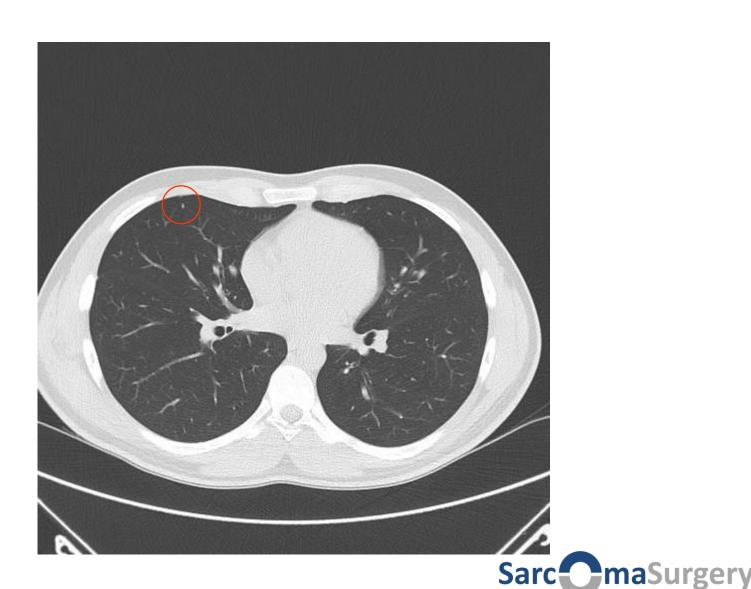

Ulna; diaphysis Follow-up RX: September 16, 2013

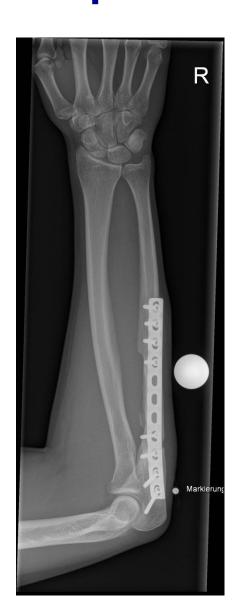

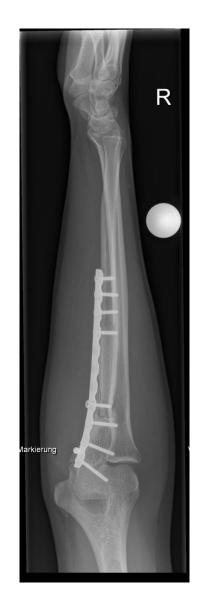



Ulna; diaphysis Follow-up CT- Thorax: September 16, 2013

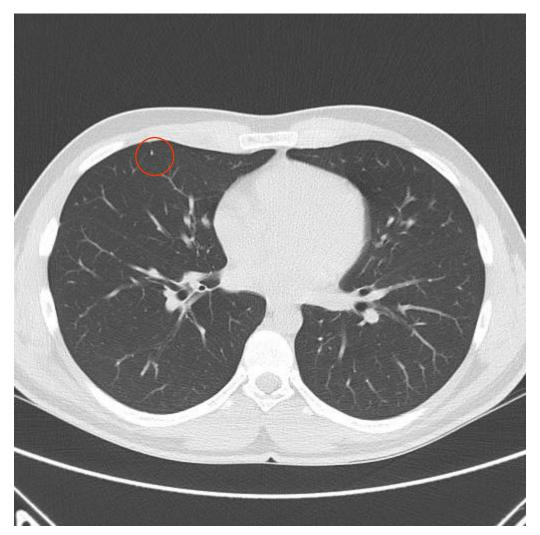



Ulna; diaphysis Follow-up CT- Thorax: May 15, 2017

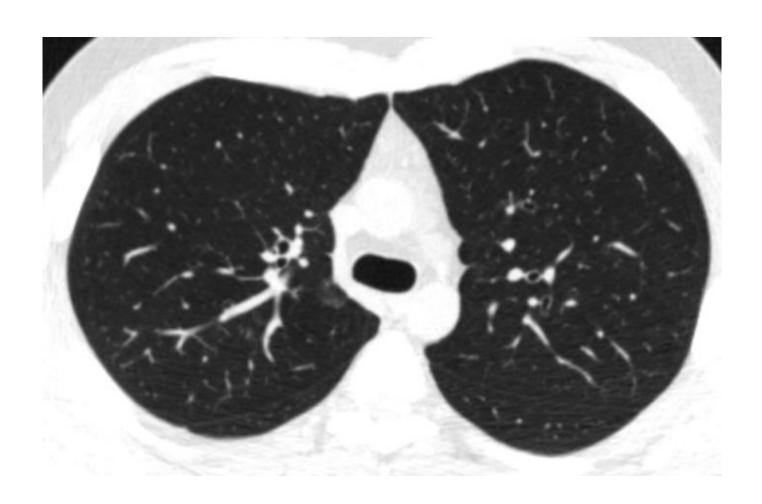



Ulna; diaphysis Follow-up CT- Thorax: May 15, 2017



